DOI: 10.7860/JCDR/2016/21741.8716

Pathology Section

# Clinicopathological Study of Surface Epithelial Tumours of the Ovary: An Institutional Study

NALINI MODEPALLI<sup>1</sup>, SUGUNA BELUR VENUGOPAL<sup>2</sup>

## **ABSTRACT**

**Introduction:** It is an established fact that tumours of ovary inherit a spectrum of histogenetic background, the variety being more than any other organ. Surface epithelial stromal tumours of ovary being the most common type of ovarian tumours form a complicating and baffling subject in the history of oncology and hence, are an interesting topic for study.

**Aim:** The aim of this study was to categorize the surface epithelial tumours of ovary into benign, borderline and malignant, to study their clinical and histopathological pattern and to compare their incidences with other studies.

Materials and Methods: This is a 5 year (3 years of retrospective + 2 years of prospective) study conducted during the period of June 2006 to May 2011. It consisted of 139 cases (141 tumours/lesions). The relevant clinical details about the patient were retrieved from hospital data.

Results: The 141 surface epithelial tumours from 139 cases accounted for 66.2% of all the ovarian tumours encountered

during the study period. The mean age of diagnosis in our study was 42.4 years. The most common clinical presentation was mass in abdomen. 90.6% of tumours were unilateral and 9.4% cases were bilateral. Right sided tumours (59.8%) were more common than left sided tumours (40.14%). 82.3% were benign tumours, 12.1% were malignant and 5.7% tumours belonged to the borderline category.

**Conclusion:** Surface epithelial tumours present a great challenge to the gynecologic oncologist because non-neoplastic ovarian lesions can form a pelvic mass and potentially mimic a neoplasm. Their proper recognition and histopathologic classification is essential for appropriate management as malignant tumours are usually picked up at an advanced stage owing to their asymptomatic nature and inaccessible site for aspiration cytology and biopsy. Histopathological examination still remains the mainstay in diagnosis of these neoplasms.

Keywords: Benign, Borderline, Malignant, Surface Epithelial ovarian tumours

# **INTRODUCTION**

In women of all age groups ovarian masses are a common occurrence, with approximately 8% of asymptomatic women aged between 25 to 40 years. About 80% of ovarian tumours are benign, and these occur mostly in young women between 20 and 45 years whereas borderline tumours occur at slightly older age. Incidence of malignant tumours increases with age, occurring predominantly in pre-menopausal and perimenopausal women. Ovarian cancer is the sixth most common cancer among women and is also the seventh leading cause of cancer deaths among women worldwide [1,2]. Ovaries are the third leading site of cancer among women trailing behind cervical and breast cancer according to the Indian cancer registries [1,3].

90% of all ovarian carcinomas and two thirds of all ovarian neoplasms are surface epithelial tumours. These tumours assume a wide array of histological pattern making it an interesting topic for study. Knowledge of the type of tumour and differentiation helps in judicious management of the patient in terms of appropriate treatment and follow-up [4-6]. The aim of this study was to categorise these lesions into benign, borderline and malignant, to study their clinical and histopathological pattern and to compare their incidences with other studies.

#### **MATERIALS AND METHODS**

This is a 5 year (3 years of retrospective and 2 years of prospective) study of 139 cases conducted over the period from June 2006 to May 2011 after obtaining Institutional Ethical Committee clearance. The ovarian tissue for the study was obtained from hysterectomy with unilateral or bilateral oophorectomy specimens, oophorectomy and ovarian cystectomy specimens that were received in the histopathology section of our department. The relevant clinical

details about the patient were retrieved from the hospital data. All the lesions, which on histopathological examination, were diagnosed as surface epithelial tumours listed under the WHO classification of primary ovarian tumours were included in the study. Non-neoplastic lesions, tumour like conditions, paraovarian lesions and metastatic tumours were excluded. All the received samples were fixed in 10% buffered formalin. Careful gross examination was done including external appearance, capsule breech and examination of serial cut-sections. Cyst walls, solid and papillary areas and any unusual areas were sampled for microscopy. They were processed routinely; 4-5 micron thick sections were taken, stained with Haematoxylin and Eosin (H&E) and examined microscopically. The tumours were classified into benign, borderline and malignant categories based on the WHO classification [4]. Immunohistochemistry was done in cases of mucinous cystadenocarcinoma to prove that they were primary ovarian carcinoma and to exclude metastatic tumours [5,6].

## **RESULTS**

A total of 141 surface epithelial tumours of the ovary were seen in 139 patients with 2 patients having double pathology. Of the 141 tumours, 117 (83.01%) were benign, 7 (4.9%) were borderline and 17 (12.1%) were malignant [Table/Fig-1]. Serous cystadenoma (56, 39.7%) was the most common benign lesion [Table/Fig-2] followed by mucinous cystadenoma (46, 32.6%) [Table/Fig-3]. Out of the total malignant cases (17,12.1%), serous cystadenocarcinoma was most common (13, 9.22%) [Table/Fig-4], followed by 2 cases of mucinous cystadenocarcinoma [Table/Fig-5] and one each of clear cell carcinoma [Table/Fig-6] and endometrioid carcinoma [Table/Fig-6]. Out of the 7 cases of borderline lesions [Table/Fig-7] 4 were mucinous followed by 3 of the serous type. Age

Nature of Tumours	No. of Cases	Percentage
SEROUS TUMOURS	87	61.7%
A. Benign	71	50.35%
Serous cystadenoma	53	37.5%
Papillary serous cystadenoma	8	5.6%
Serous cystadenofibroma	6	4.2%
Adenofibroma	2	1.4%
Serous papillary cystadenofibroma	2	1.4%
B. Borderline	3	2.1%
Serous	1	0.7%
Papillary serous	1	0.7%
Serous cystadenofibroma	1	0.7%
C. Malignant	13	9.2%
Serous cystadeno carcinoma	5	3.5%
Papillary serous cystadeno carcinoma	7	4.9%
Solid type	1	0.7%
SEROMUCINOUS CYSTADENOMA	3	2.1%
MUCINOUS	46	32.6%
A. Benign	40	28.6%
Cystadenoma	39	27.9%
Cystadenofibroma	1	0.7%
B. Borderline	4	2.8%
C. Malignant	2	1.4%
Cystadenocarcinoma	2	1.4%
TRANSITIONAL - Brenner Tumour	3	2.1%
CLEAR CELL TUMOUR - Carcinoma	1	0.7%
ENDOMETRIOID TUMOUR – CARCINOMA	1	0.7%

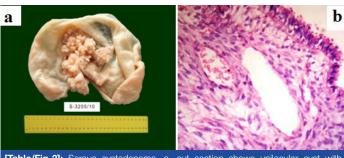

[Table/Fig-1]: Classification and distribution of surface epithelial tumours.

[Table/Fig-2]: Serous cystadenoma. a. cut section shows unilocular cyst with papillary excrescences. b. Histology showing a simple cyst lined by a single layer of ciliated columnar epithelium resting on a fibrocollagenous stroma (H & E, 40X).

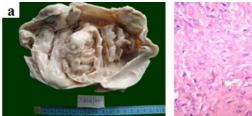

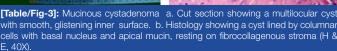

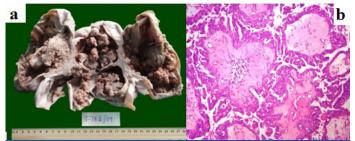

**[Table/Fig-4]:** Papillary serous cystadenocarcinoma. a. Cut section shows multiloculated cyst with intra-cystic papillary excrescences and complex branching papillae. b. Histology shows papillary architecture with thick fibrovascular core, stratification and nuclear pleomorphism (H & E, 40X).

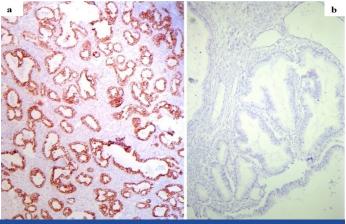

[Table/Fig-5]: Mucinous carcinoma – IHC. a. Strong epithelial membrane positivity for CK7(IHC, 10X). b. CK 20 negative (IHC, 10X).

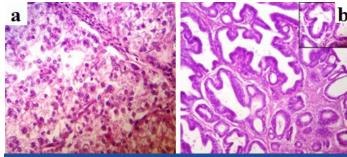

[Table/Fig-6]: a) Clear Cell Carcinoma - Histology shows solid sheets and tubulopapillary pattern of cells with abundant clear cytoplasm separated by delicate fibrovascular septae (H & E, 40X). b) Endometrioid Carcinoma - Histology shows confluent glandular pattern with back to back appearance and minimal stroma in between (H & E, 10X). Inset – Higher power view of the same (H & E, 40X)

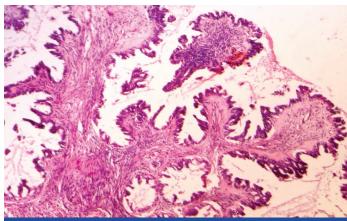

[Table/Fig-7]: Borderline serous tumour. Histology showing hierarchial branching pattern with thick papillae. Lining epithelium showing budding, stratification and cytologic atypia (H & E, 10X).

range varied from 14-76 years. Mean age at diagnosis was 42.4 years. Maximum number of patients were in the 40-49 year age group (35.3%). The most common clinical presentation was mass abdomen seen in 58.9% cases [Table/Fig-8]. The details regarding external surface, locularity and frequency of papillary projections have been mentioned in [Table/Fig-9].

A case of synchronous primary malignant tumors of ovary, fallopian tube and cervix was encountered in the study. One case showed serous cystadenofibroma on the right and serous cystadenoma on the left. Other case had papillary serous cystadenoma on the right and borderline serous on the left. A mixed epithelial tumour with serous cystadenofibroma along with a minor component of brenner tumour was also seen in this study.

## **DISCUSSION**

Surface epithelial tumours are derived from the ovarian surface epithelium which develops from the coelomic epithelium (modified mesothelium) which lines the ovary. This epithelium penetrates the underlying mesenchyme to form mullerian duct. The various

Age distribution (years) (%)		Clinical Presentation (%)		
		Mass abdomen	58.9	
		Pain abdomen	35.5	
<20	2.8	Abnormal bleeding Per Vagina	8.7	
20-29	15.8	Post menopausal Bleed	4.8	
30-39	18	Ascitis	14.9	
40-49	35.3	Fever	0.7	
50-59	15.1	Gastrointestinal tract symptoms	2.8	
60-69	6.5	Genitourinary symptoms	1.4	
>70	6.5	Infertility	1.4	
		Asymptomatic	11.3	

[Table/Fig-8]: Age distribution and clinical presentation of surface epithelial tumours.

Type of	External surface (%)		Locularity (%)		Papillary
tumor	Smooth	Nodular	Unilocular	Multilocular	projections (%)
Serous	60.2	28.9	68	32	58
Mucinous	54.3	43.5	15	85	4.3

[Table/Fig-9]: External surface, locularity and frequency of papillary projections.

histological types of ovarian surface epithelium tumours such as tubal type in serous neoplasms, endometrial type in endometrioid tumours and endocervical type in atleast some mucinous neoplasms are attributed to this embryonic proximity [5].

As women approach menopause, the ovarian surface epithelium often extends into the underlying stroma to form inclusion glands, which may become cystic. Surface epithelial tumours can arise directly from the surface epithelium and can grow outwardly, but more often they originate from inclusion glands, thus, accounting for the cystic (endophytic) nature of most of these tumours. These tumours become solid when they contain a large stromal component or when malignant cells within them proliferate [7,8].

Most of these tumours are composed of more than one cell type. They are usually classified based on predominant cell type. When the tumours are composed of two or more of the five major cell types (serous, mucinous, endometrioid, clear cell and transitional) and the 2<sup>nd</sup> or 3<sup>rd</sup> predominant cell type together account for > 10% of tumour epithelium, they are termed as mixed epithelial tumours [5].

Differentiation and extent of proliferation of the epithelium form the basis of classification of surface epithelial tumours. The most important group of neoplasms, which arises from epithelial tumours are classified according to following parameters [9]: 1) Cell type: serous/ mucinous/ endometrioid/ clear; 2) Pattern of growth: cystic /solid; 3) Amount of fibrous stroma; 4) Atypia and invasiveness: benign/ borderline/ malignant.

Epidemiological studies of ovarian cancer rely on accurate tumour classification [7]. In 1973, WHO gave a classification based on gross features, which is clearly devoid of any validity. In late 1980, International Society of gynaecologic pathologists proposed a classification which was based on histogenesis, which is now adopted as WHO classification [6,7].

Advances in molecular biology correlated with morphologic studies and have led to the proposal of a new model of carcinogenesis with important clinical implications. Based on clinicopathologic features and characteristic molecular genetic changes, surface epithelial tumours were typed into two broad categories – Type I and Type II. This does not refer to the histopathologic diagnostic terms [8,10,11]. As genetic analysis was not carried out in our study, due to financial constraints, this typing was not incorporated in the present study. Type I tumours are low grade, relatively indolent neoplasms arising from well characterized precursor lesions (borderline tumours and endometriosis). This group includes low grade serous tumours (invasive micropapillary serous carcinoma),

low grade endometrioid tumours, tentative clear cell carcinomas and mucinous carcinomas. These tumours harbor somatic mutations of genes encoding protein kinases including KRAS, BRAF, PIK3CA and ERBB2 and other signaling molecules namely PTEN and CTNNB1 ( $\beta$  catenin). Mucinous and borderline serous tumours seem to arise from cystadenomas while clear cell tumours and borderline endometrioid tumours arise from endometriosis (endometriotic cysts and endometriomas) [11].

Type II tumours are aggressive, high grade neoplasms which arise denovo. They include high grade serous carcinoma which are said to arise from intra-epithelial carcinomas, majority of which have been detected in tubal fimbriae. These tumours have TP53 mutations, which are interestingly detected in tubal intra-epithelial carcinoma designated recently as "p53 signature" [10,11]. It is important to recognize type II tumours, as they account for vast majority of ovarian cancer deaths.

Progression of ovarian cancers is poorly understood. Presumption that carcinoma arises in the ovary and is confined to the ovary for sometime before disseminating into pelvis, abdominal cavity and distant sites forms the basis of International Federation of Gynaecology and Obstetrics (FIGO) staging system[11]. Study of precursor of ovarian cancers is difficult as ovaries are not readily accessible for screening, and identification of putative precursor lesion is based on the microscopic examination of resected ovary. Hence, natural history of lesion cannot be observed [5,11].

Surface epithelial tumours account for approximately two thirds of all ovarian neoplasms and their malignant forms represent 90% of all ovarian cancers [5]. In our study, surface epithelial tumours accounted for 66.2% of ovarian tumours, which is consistent with the studies done by Zaman et al., [12]. Age is described as an independent prognostic factor in ovarian tumours [12]. Ovarian cancer rates increase exponentially with age [11]. Approximately 1 in 8 tumours in patients aged <45years is malignant, which by contrast increases to one in 3 in older women. Borderline tumours are seen in women in their 30's. The mean age of diagnosis in our study was 42.4 years. The age varied from 14-76 years [Table/Fig-8]. The age distribution was comparable with studies done by Zaman et al., Pilli et al., Jha et al., Kayastha et al., and Mankar et al., [12,13-16].

In our study, mass abdomen seen in 58.9% cases was the most common presenting symptom followed by pain abdomen (35.5%) [Table/Fig-8]. Malignant tumours most commonly presented with ascitis and mass abdomen. These findings were comparable with the studies done by Maheshwari et al., [17]. Pain abdomen was the most common finding in the study done by Mankar et al., [16]. Menstrual irregularities were more common in the study done by Kanthikar et al., [18].

The laterality of ovarian cancers is a clue to their nature [19]. Bilaterality is a common feature of metastatic tumours and an important diagnostic clue. But, one has to be cautious while diagnosing them, as typical serous or undifferentiated carcinomas can also be bilateral [5]. In our study, majority of the cases (90.6%) were unilateral. Kanthikar et al., also reported higher incidence of unilateral tumours in their study [18].

Right sided tumours were more common compared to the left sided tumours in our study and this finding was consistent with the studies done by Pilli et al., Ramachandra et al., and Saxena et al., [13,20,21]. Study done by Madan et al., reported a higher incidence of left sided tumours [22].

Benign serous tumours are usually small and the mucinous tumours present as huge masses [9]. The smallest tumour in our study was a serous cystadenoma measuring (3x2x1)cm and the largest tumour was mucinous cystadenoma measuring (43x30x5)cm. Careful examination of the external surface, sectioned surface along with appropriate sampling is essential for rendering a correct diagnosis.

Benign serous tumours have a smooth external surface since majority of them are unilocular, while mucinous tumours show a nodular external surface owing to their multilocular nature [7,9]. Malignant tumours exhibit breach of capsule and variegated appearance with predominant solid areas with hemorrhage and necrosis, while benign tumours do not [4,9]. The same was observed in our study also. Papillary projections on cut section can be seen in benign, borderline or malignant tumours [4,7,9]. In the present study, they were seen more frequently with serous tumours (58%) than with mucinous tumours (4.3%).

Like all other tumours even surface epithelial tumours of ovary are differentiated based on atypia and invasiveness as benign and malignant tumours. In addition, they also exhibit an intermediate borderline category referred to as "tumours of low malignant potential" [6]. These are low grade cancers with limited invasive potential and hence, have better prognosis than fully malignant ovarian carcinomas. In our study, 82.3% were benign tumours, 12.1% malignant tumours. 5.7% tumours belonged to the borderline category. In comparison with the studies done by Zaman et al., Pilli et al., Jha et al., Mankar et al., Maheshwari et al., Forae GD et al., and Dhawar et al., [12,13,14,16,23,24], the incidence of malignant tumours in our study was low. This is probably because the study was undertaken in a general hospital where malignant tumours when diagnosed before surgery get referred to speciality oncology centers.

Histopathologic diagnosis of ovarian tumours is based on pattern-cell-type approach. Based on the cell types, we had 61.7% serous tumours, 34.8% mucinous tumours, one clear cell carcinoma, one endometrioid carcinoma and 3 benign transitional cell tumours. The frequency of occurrence of these tumours were comparable to the studies done by Kanthikar et al., Dhawar et al., Kar Tushar et al., and Swamy et al., [18,24-26].

Ancillary techniques like Immunohistochemistry which are sparsely used in diagnosis of ovarian tumours, finds its use here to distinguish primary ovarian mucinous carcinoma from metastatic colorectal adenocarcinomas. Ovarian mucinous carcinomas (intestinal type) show strong positivity when stained with Cytokeratin (CK)7 and exhibit variable positivity for CK20. Colorectal carcinomas stain strongly with CK20 but do not stain with CK7 [27,28]. Two cases in our study were diagnosed based on CK7 positivity and CK20 negativity.

We had a case of triple synchronous primary malignancies of female genital tract comprising primary cystadenocarcinomas of fallopian tube and ovary with adenosquamous carcinoma of the cervix. Synchronous multiple tumours of female genital tract are rare, comprising only 1.6% of genital neoplasms [29]. Cases of triple synchronous primaries are extremely rare with only 4 cases reported till date involving cervix, ovary and endometrium. This is the first reported case of synchronous malignancies of fallopian tube, ovary and cervix.

# **LIMITATION**

- 1. Genetic analysis was not carried out due to financial constraints.
- 2. Study was undertaken in a single general hospital where malignant tumours, when diagnosed before surgery get referred to speciality oncology centers.

#### CONCLUSION

Advances in molecular biology and large volumes of literature on use of ancillary techniques for better understanding of surface epithelial tumours are on the rise, but still morphological study by histopathological techniques are still the backbone for diagnosis of these tumours.

# **REFERENCES**

- [1] Parkin DM, Bray F, Ferlay J, Pisani P. Global cancer statistics, 2002. CA Cancer J Clin 2005;55:74-108.
- [2] Basu P, De P, Mandal S, Ray K, Biswas J. Study of pattern of care of ovarian cancer patients in specialized cancer institute in Kolkata, Eastern India: *Indian J Cancer*. 2009;46(1):28-33.
- [3] Consolidated Report of Population Based Cancer Registries 2001-2004. National Cancer Registry Program Bangalore: Indian Council of Medical Research. 2006.
- [4] Tavassoli FA, Devilee P. WHO classification of tumours. Pathology and Genetics. Tumours of Breast and Female Genital Organs. Lyon; IARC Press: 2003.
- [5] Clement PB, Young HR. Sternberg's Diagnostic Surgical Pathology, 5th Edition. Ovarian Surface Epithelial-Stromal Tumours. 2010 Lippincott Williams & Wilkins. 2272-306.
- [6] Scully RE. International Histological Classification of Turnours: Histological Typing of Ovarian Turnours. 2<sup>nd</sup> edition. Heidelberg: Springer-Verlag, 1998.
- [7] Seidman JD, Russell P, Kurman RJ. Surface epithelial tumours of ovary. Chapter 18. In Blaustein's Pathology of Female genital Tract. 5<sup>th</sup> edition. New York. Springer 2004.791-904.
- [8] Kurman RJ, Shih I-M. Pathogenesis of ovarian cancer: lessons from morphology and molecular biology and their clinical implications. Int J Gynecol Pathol. 2008;27:151– 60.
- [9] Ovary RJ. In: Ackerman's Surgical Pathology vol 2 (9th edition). St Louis: Mosby; 2004:1649-1736.
- [10] Kurman RJ, Visvanathan K, Roden R, et al. Early detection and treatment of ovarian cancer: shifting from early stage to minimal volume of disease based on a new model of carcinogenesis. Am J Obstet Gynecol. 2008;198:351–56.
- [11] Seidman JD, Cho KR, Ronnett BM, Kurman RJ. Surface Epithelial Tumours of the Ovary. Chapter 14. In Blaustein's Pathology of Female genital Tract. 6th edition. Springer New York. 2010.682-685.
- [12] Zaman S, Majid S, Hussain M, Chughtai O, Mahboob J, Chughtai S. A retrospective study of ovarian tumours and tumour-like lesions. *Journal of Ayub Medical College Abbottabad*. 2010;22(1):104-08.
- [13] Pilli GS, Sunitha KP, Dhaded AV, Yenni VV. Ovarian tumours a study of 282 cases. J Indian Med Associ. 2002;100(7):420-24.
- [14] Jha R, Karki S. Histological pattern of ovarian tumours and their age distribution. Nepal Medial College Journal. 2008;10(2):81-85.
- [15] Kayastha S. Study of ovarian tumours in Nepal Medical College Teaching Hospital: Nepal Medical College Journal. 2009;11(3):200-02.
- [16] Mankar DV, Jain GK. Histopathological profile of ovarian tumours: A twelve year institutional experience. Muller Journal of Medical Sciences and Research. 2015;6:107-11.
- [17] Maheshwari V, Tyagi SP, Sexena K, Tyagi N, Sharma R, Aziz M, et al. Surface epithelial tumours of the ovary. *Indian J Pathol Microbiol*. 1994;37(1):75-85.
   [18] Kanthikar SN, Dravid NV, Deore PN, Nikumbh DB, Suryawanshi KH. Clinico-
- [18] Kanthikar SN, Dravid NV, Deore PN, Nikumbh DB, Suryawanshi KH. Clinico-Histopathological analysis of neoplastic and non-neoplastic lesions of the ovary: A 3-Year prospective study in Dhule, North Maharashtra, India. Journal of Clinical and Diagnostic Research: JCDR. 2014;8(8):FC04-FC07.
- [19] Crum C. The female genital tract. In: Robbins and Cotran and disease (7th edition) Kumar V, Abbas A K, Nelson Fausto (Eds) Philadelphia: Saunders; 2004; 1092-1104.
- [20] Ramachandra G, Harilal KR, Chinnamma KK, Thangavelu H. Ovarian neoplasms: A study of 903 cases. *J Obstet Gynecol India*. 1972;22:309-15.
   [21] Saxena KM, Devi G, Prakash P. Ovarian neoplasms: A retrospective study of 356
- [21] Saxena KM, Devi G, Prakash P. Ovarian neoplasms: A retrospective study of 356 cases: J Obst Gynaec Ind. 1980;20(6):522-27.
- [22] Madan SP, Mohsin S, Hameed F, Saxena K. Epithelial tumours of the ovary. Indian J Pathol Microbiol. 1978;21:281-89.
- [23] Forae GD, Aligbe JU. Ovarian tumours among Nigerian females: A Private practice experience in Benin City, Nigeria. Advanced Biomedical Research. 2016;5:61.
- [24] Dawar R. Surface epithelial tumours of ovary. *Indian Journal of Medical & Paediatric Oncology*. 2004;25(1):5-9.
- [25] Tushar K, Asanranthi K, Mohapatra PC. Intraoperative cytology of ovarian tumours. J Obstet Gynecol India. 2005;55(4):345-49.
- [26] Swamy GG, Satyanarayana N. Clinicopathological analysis of ovarian tumours A study on five years samples. Nepal Medical College Journal. 2010;12(4):221-23.
- [27] Zaloudek C, Brenda WN. The ovary and fallopian tube. In: Silverberg's principles and practice of surgical pathology. Steven G. Silverberg (Ed) Virginia: Churchill Livingstone; 2006; 1987-2063.
- [28] McCluggage WG. Recent advances in immunohistochemistry in the diagnosis of ovarian neoplasms. *J Clin Pathol*. 2000;53;327-34.
- [29] Tong S-Y, Lee Y-S, et al. Clinical analysis of synchronous neoplasms of female reproductive tract. Eur J Obstet Gynecol Reprod Biol. 2008;136:78-82.

#### PARTICULARS OF CONTRIBUTORS:

- 1. Assistant Professor, Department of Pathology, Rajarajeswari Medical, College and Hospital, Bangalore, Karnataka, India.
- 2. Professor and HOD, Department of Pathology, Kempegowda Institute of Medical Sciences, Bangalore, Karnataka, India.

### NAME, ADDRESS, E-MAIL ID OF THE CORRESPONDING AUTHOR:

Dr. Nalini Modepalli,

Flat No. 104, 2<sup>nd</sup> Floor, Shravanthi Orchids, 1st Main, Revenue Layout, Padmanabhanagar, Bangalore – 560070, Karnataka, India. E-mail: doctor.nalini@gmail.com

FINANCIAL OR OTHER COMPETING INTERESTS: None.

Date of Submission: May 30, 2016
Date of Peer Review: Jun 20, 2016

Date of Acceptance: Aug 04, 2016

Date of Publishing: Oct 01, 2016